Annexe 2 : Photographie des différentes lésions

Dermatose polymorphe de la grossesse :

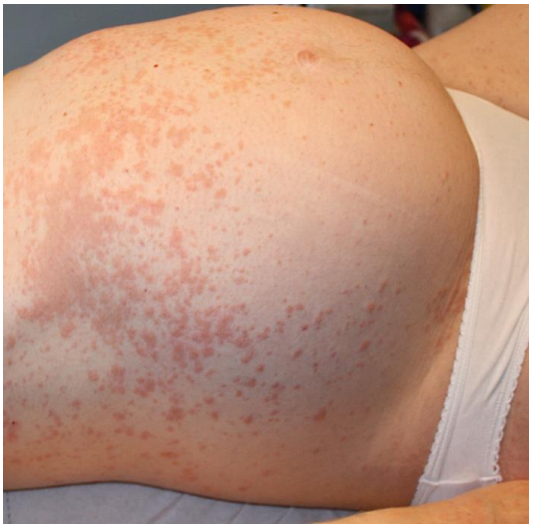

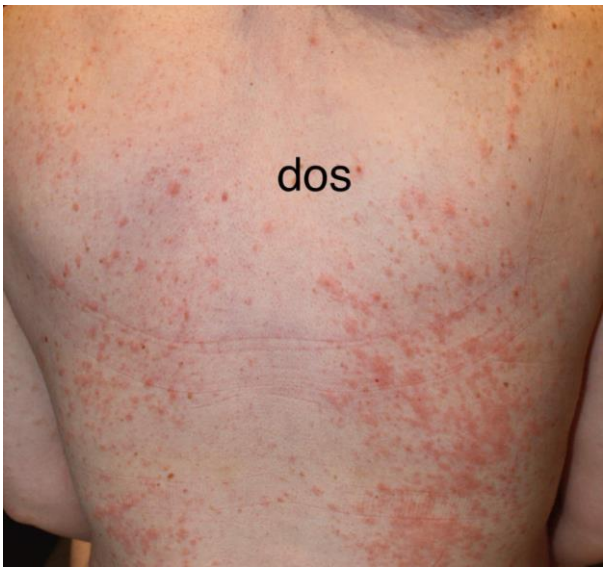

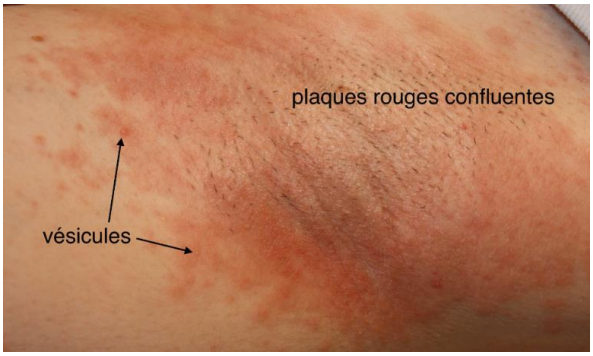

Pemphigoïde de la grossesse

Gale

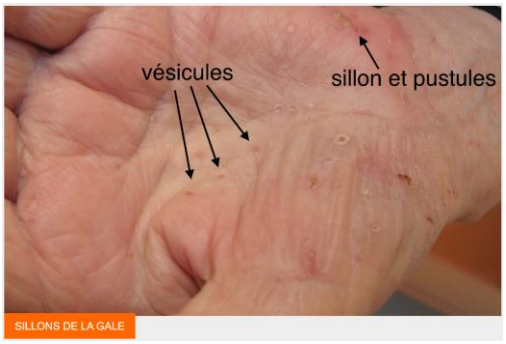
vésicules
sillon et pustules
SILLONS DE LA GALE

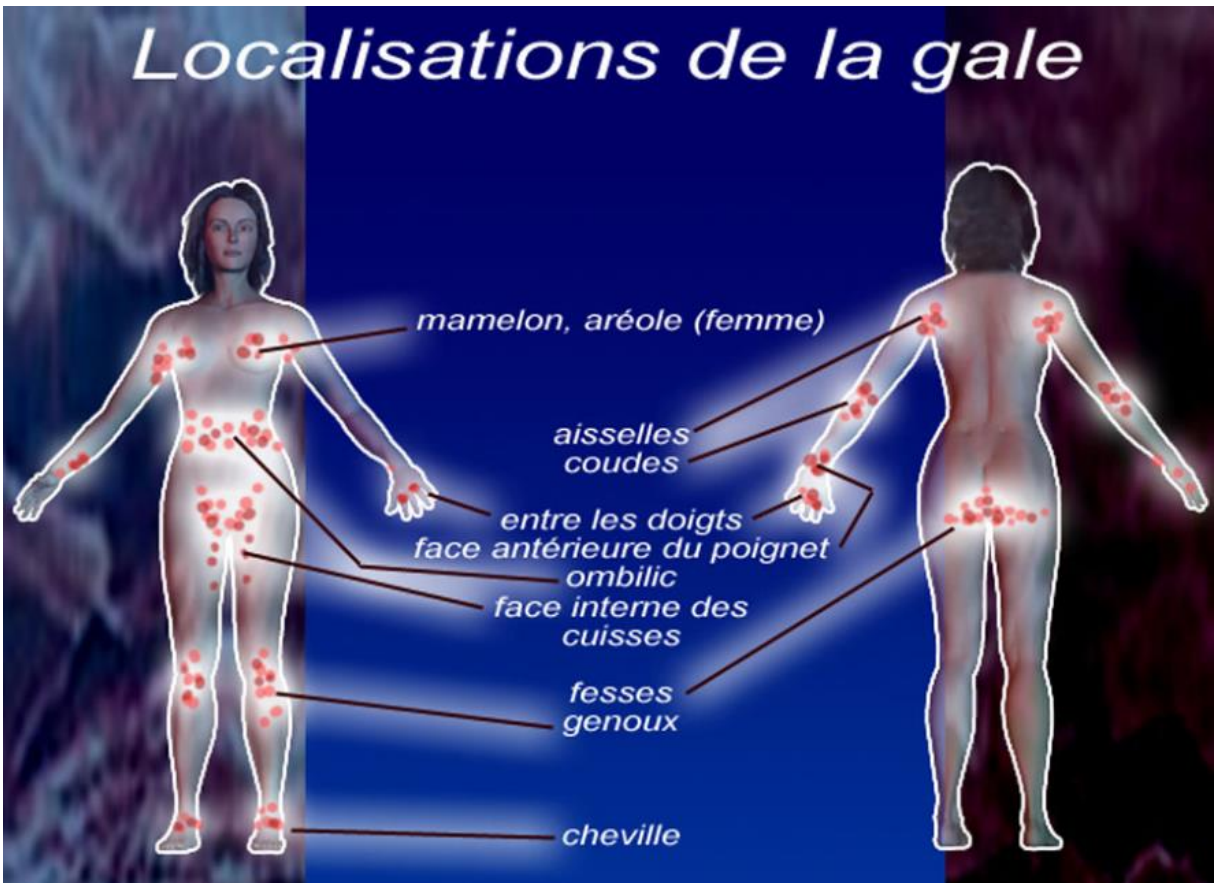
Localisations de la gale
mamelon, aréole (femme)
aisselles
coudes
entre les doigts
face antérieure du poignet
ombilic
face interne des
cuisses
fesses
genoux
cheville